Quick Clinical Reference Chart for Visual Inspection with Lugol's iodine (VILI)

VILI NEGATIVE



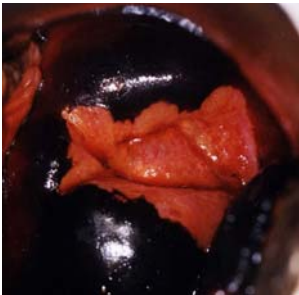

Black squamous epithelium. No colour change in columnar epithelium. No yellow areas



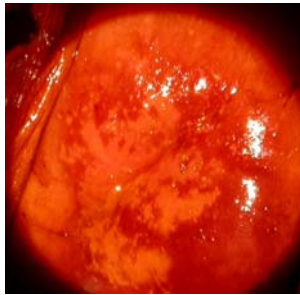

Patchy, cotton wool, scattered yellow areas indicating immature squamous metaplasia and inflammation



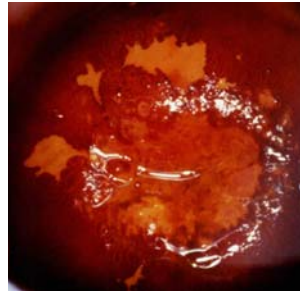

'Satellite' yellow areas away from SCJ



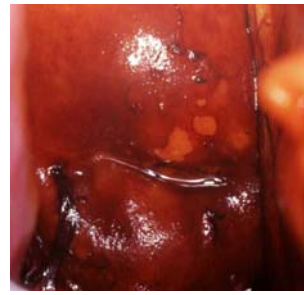

Pepper-like yellow areas due to inflammation away from SCJ

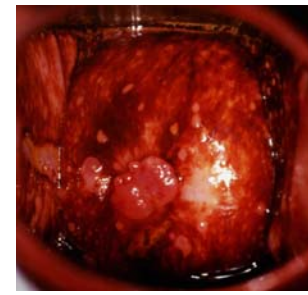

Pepper-like scattered yellow spots all over the Cx due to inflammation. No iodine uptake in the polyps

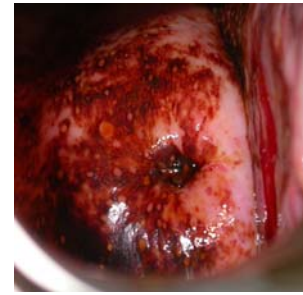

Leopard like appearance due to scattered yellow areas

VILI POSITIVE



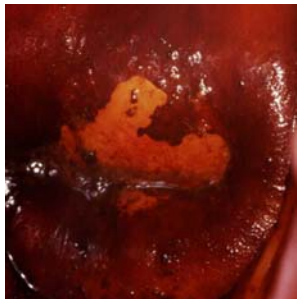

Well-defined yellow area touching the SCJ in the upper lip



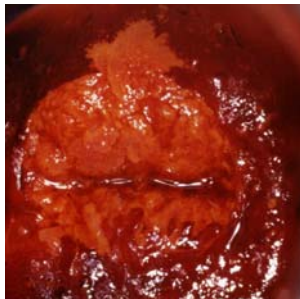

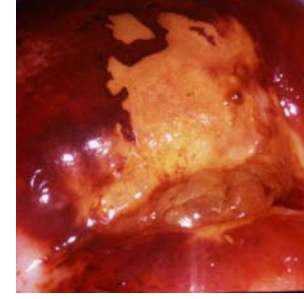

Circum-oralificial, large yellow areas extending into the canal



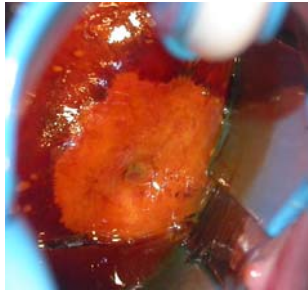

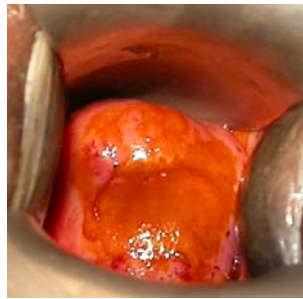

CANCER



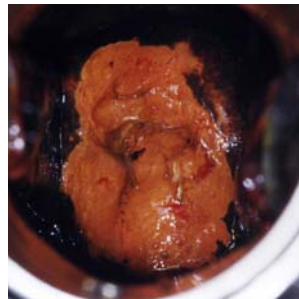

Dense, thick, irregular yellow coloration of the growth on the Cx



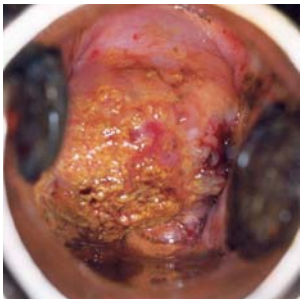

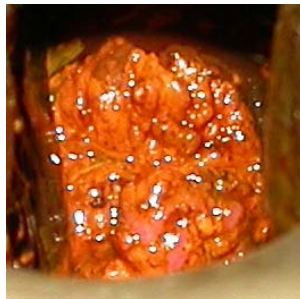

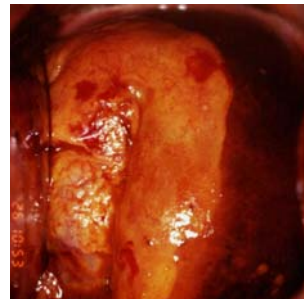

SCJ: Squamocolumnar junction

Source: R. Sankaranarayanan, Ramani S. Wesley. A practical manual on visual screening for cervical neoplasia (IARC technical publication No 41) Available from: press@iarc.fr (IARC Press)

